

Kinderchirurgische Klinik Kinderspital Luzern		Mitrofanoff-Stoma
<u>Cutane Implantationstechnik</u>		
2015 Dr.Winiker		Seite 1 / 1

Mitrofanoff – Stoma

Implantations-Techniken des cutanen Stomas

1.Einfaches Stoma

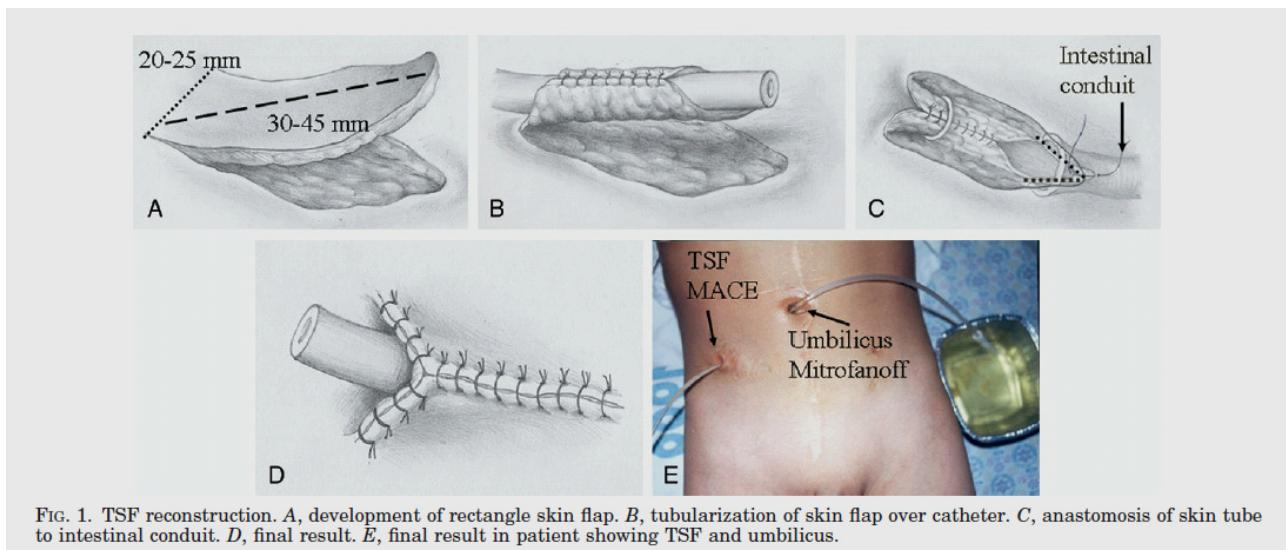

FIG. 1. TSF reconstruction. A, development of rectangle skin flap. B, tubularization of skin flap over catheter. C, anastomosis of skin tube to intestinal conduit. D, final result. E, final result in patient showing TSF and umbilicus.

2.VQZ - Stoma

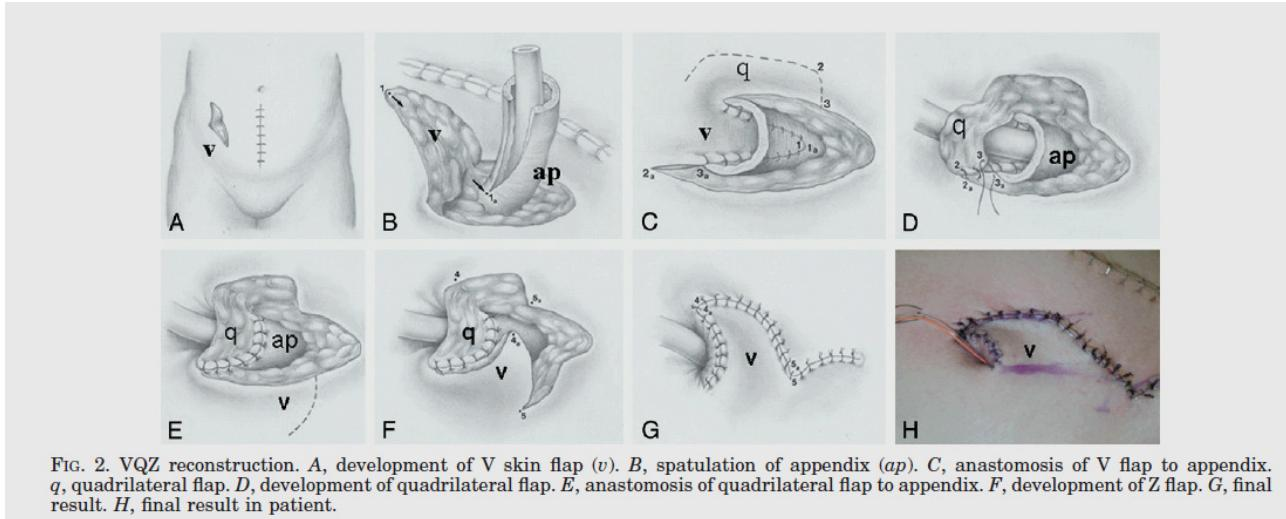

FIG. 2. VQZ reconstruction. A, development of V skin flap (v). B, spatulation of appendix (ap). C, anastomosis of V flap to appendix. q, quadrilateral flap. D, development of quadrilateral flap. E, anastomosis of quadrilateral flap to appendix. F, development of Z flap. G, final result. H, final result in patient.

Literatur:

- 1.Murthi GV et al. - Urology, 2006;68:661-2
- 2.Landau EH et al. - Journal of Urology – 2008;180: 1761-1766
- 3.England RJ et al. – Journal of Urology – 2007;178: 2607-10